# **Dermatology International**

## **Editor-in-Chief**

#### Sidharth Sonthalia

MD, DNB, MNAMS, FISD, Medical Director & Consultant Dermatologist, Skinnocence: The Skin Clinic & Research Center, Gurgaon, INDIA.

## **Associate Editor**

Deepshikha Khanna

Consultant Dermatologist & Specialist Lal Bahadur Shastri Hospital, New Delhi, INDIA.

Rajat Kandhari

Consultant Dermatologist, Dr Kandhari's Skin & Dental Clinic, NewDelhi, INDIA

## Assistant Editors

Ankur Talwar, MD

Assistant Professor, Hind Institute of Medical Sciences Lucknow, INDIA

#### Hamed Zartab, Msc, MD

Post Doctoral Research fellow in Dermatology, Center for Research & Training in Skin Diseases & Leprosy, Tehran, IRAN

#### Ishad Aggarwal, MD

Senior Resident, Department of Dermatology, IPGMER Kolkata, INDIA

Rahul Arora, MD, DNB

Senior Resident, Dept of Dermatology & STD, UCMS & GTB Hospital, New Delhi, INDIA

Pikun Gangwani, DNB, Dip. RCPS (Glasgow), Consultant Dermatologist Dr Gangwani's Skin Clinic, New Delhi, INDIA.

Sukesh MS, MD, DNB, MNAMS

Consultant Dermatolo-Trichologist, Bengaluru, INDIA.

## National Editorial Advisory Board

#### Abhijeet Kumar Jha

Assistant Professor, Dept. of Dermatology, AIIMS, Patna, Bihar, INDIA

#### Ananta Khurana

Assistant Professor, Dr RML Hospital & PGIMER, New Delhi, INDIA

#### B.B. Mahajan

Professor and Head, Dept. of Dermatology, Government Medical College, Amritsar, Punjab, INDIA

**Brijesh Nair** 

Consultant Dermatologist, INHS Sanjivani, Kochi, INDIA

#### Farhan Rasool

Consultant Dermatologist, SISD, GK-1, New Delhi, INDIA

#### Krina Bharat Patel

Associate Professor & Head, Department of Dermatology, GMERS Medical College & Hospital, Ahmedabad, Gujarat, INDIA

#### Niti Khunger

Professor, Department of Dermatology & STD VMMC & Safdurjung Hospital, New Delhi, INDIA

#### P Nirmaladevi

Professor and HOD of Dermatology, Tirunelveli Medical College, Tirunelveli, INDIA

#### Pragya A Nair

Professor, Department of Dermatology and Venereology, Pramukhswami Medical College, Karamsad, Anand,

## Gujarat, INDIA

#### **R K Chittoria**

Additional Professor & Head, Dept of Plastic Surgery, JIPMER, Pondicherry, INDIA

#### **Rajesh Sinha**

Professor & Head, Department of Dermatology, STD & Leprosy, AIIMS, Phulwarisarif, Patna, Bihar, INDIA

#### Raksha M Patel

Professor and Head, Dept of Dermatology, STI and Leprosy, Gujarat Medical Education and Research Society (GMERS) Medical College and General Hospital, Vadodara, Gujarat, INDIA

#### Rashmi Sarkar

Professor, Department of Dermatology & STD MAMC & LN Hospital, New Delhi, INDIA

#### SN Bhattacharya

Professor & Head, Department of Dermatology & STD, UCMS & GTB Hospital, New Delhi, INDIA

#### Sanjeev Gupta

Professor, Department of Dermatology, MM Medical College, Ambala, Punjab, INDIA

Satyadarshi Patnaik

Professor & Head, Department of Dermatology MKCG Medical College, Berhampur, Odisha, INDIA

#### Shyam Verma

Senior Consultant Dermatologist, Vadodora, Gujarat, INDIA Shyamanta Barua

Assistant Professor, Department of Dermatology, Assam Medical College & Hospital, Dibrugarh, Assam, INDIA

## Supriya R. Vikhe

Assistant professor,

Department of Dermatology, Padmashri Dr Vitthalrao Vikhe Patil Foundation's Medical College & Hospital, Ahmednagar,

Maharashtra, INDIA

### International Editorial Advisory Board

#### Alireza Firooz

Director-Professor, Department of Dermatology, CRTSDL, Tehran & Director, Clinical Trial Center, TUMS, IRAN

#### Yahya Dowlati

Founder Director, Department of Dermatology CRTSDL, Tehran, IRAN

#### Sanjeev Mulekar

Senior Consultant, The Light Clinic, Riyadh, SAUDI ARABIA, Wimpole Aesthetic Centre (London, UK); and Visiting Dermatologist, Department of Dermatology, Henry Ford Hospital, Detroit, USA.

#### Giuseppe Argenziano

Associate Professor of Dermatology, Department of Dermatology, Second University of Naples, ITALY

Dhruv Gupta

Specialist Dermatologist, Lifecare Hospital, Abu Dhabi, UAE

## Inter-Disciplinary Advisory Board

#### Navjeevan Singh,

ProfessorDepartment of Pathology, UCMS-GTB Hospital, New Delhi, INDIA

#### Sonal Sharma,

ProfessorDepartment of Pathology, UCMS-GTB Hospital, New Delhi, INDIA

#### Shukla Das,

Professor Department of Microbiology, UCMS- GTB Hospital, New Delhi, INDIA

Rajat Jain,

Consultant RadiologistPrimus & Ottawa Hospitals, New Delhi, INDIA

#### Arun Kumar Sharma,

ProfessorDepartment of Community Medicine, and Head, Department of Biostatistics, UCMS-GTB Hospital, New Delhi, INDIA

Ambar Kulshreshtha,

Assistant Professor of Epidemiology, Emory University, Atlanta, Georgia, USA

**Rashmi Khurana**, Consultant & HeadDepartment of Pediatrics Kalyani-Fortis Hospital, Gurgaon, INDIA

#### Kashif Mazhar,

Consultant Otorhinolaryngologist &Head-Neck Surgeon, Carolina Ear, Nose& Throat, North Carolina, USA

#### Upreet Dhaliwal,

ProfessorDepartment of Ophthalmology, UCMS-GTB Hospital, New Delhi, INDIA

#### Kinshuk Sahaya,

Assistant Professor of Neurology &EpilepsyUniversity of Arkansas for Medical Sciences, Little Rock, AR, USA.

#### Ankur Srivastava,

Staff Specialist (Psychiatry) Mental Health Intensive Care Unit, Cumberland Hospital, Westmead, NSW AUSTRALIA

Ritu Wadhawan,

Consultant Clinical Psychologist Sydney, NSW, AUSTRALIA

#### Arti Gupta,

Senior Gynecology Surgeon & Obstetrician, Mayom Hospital, Gurgaon, INDIA

Ashish Rai,

Senior Plastic SurgeonJaypee Hospital, Noida INDIA

Hansa Gupta,

Senior Consultant Cardiologist, ParasHospital, Gurgaon, INDIA

Amit Bhargava, Senior Consultant Endocrinologist, MaxHospital, Saket, New Delhi, INDIA

UK Shrivastav,

Senior SurgeonMayom Hospital, Gurgaon, INDIA

Divesh Gulati,

Consultant Orthopedic Surgeon & Jointreplacement Specialist, Fortis Hospital, New Delhi, INDIA

Ashu Abhishek,

Associate ConsultantDepartment of Radio-Oncology Medanta: The Medicity, Gurgaon, INDIA

KPS Raghav,

Assistant ProfessorMD Anderson Cancer Center University of Texas, Houston, USA

#### Managing Editor

A. Lal

#### **Publication Editor**

Manoj Kumar Singh

#### Corresponding address

Red Flower Publication Pvt. Ltd. 48/41-42 DSIDC, Pocket-II, Mayur Vihar Phase-I Delhi -110 091(India) Phone: 91-11-22754205/45796900, Fax: 91-11-22754205 E-mail: redflowerppl@gmail.com Web:www.rfppl.co.in

All right reserved. The views and opinions expressed are of the authors and not of the **Dermatology International**. **Dermatology International** does not guarantee directly or indirectly the quality or efficacy of any product or service featured in the advertisement in the journal, which are purely commercial.

**Dermatology International (DI)** is dedicated to the clinical and continuing education needs of the entire dermatologic community. Original, peer-reviewed articles cover clinical and investigative studies, treatments, new diagnostic techniques, and other topics relating to the prevention, diagnosis, and treatment of disorders of the skin. The article categories within the journal are: cutaneous biology; clinical and laboratory investigations; contact dermatitis & allergy; dermatological surgery & lasers; dermatopathology; epidemiology & health services research; paediatric dermatology; photobiology; and therapeutics.

#### Subscription Information

India

Individual (1 year): Rs.500 Life Subscription (Valid for 10 Years): Rs.5000 Institutional (1 year): Rs.5000

Rest of the World Individual (1 year) USD 50 Insitutional (1 year) USD 500

#### Payment methods

Bank draft / cashier & order / check / cheque / demand draft / money order should be in the name of **Red Flower Publication Pvt. Ltd.** payable at **Delhi**.

International Bank transfer / bank wire / electronic funds transfer / money remittance / money wire / telegraphic transfer / telex

- 1. Complete Bank Account No. 604320110000467
- 2. Beneficiary Name (As per Bank Pass Book): Red Flower Publication Pvt. Ltd.
- 3. Address: 41/48, DSIDC, Pocket-II, Mayur Vihar Phase-I, Delhi 110 091(India)
- 4. Bank & Branch Name: Bank of India; Mayur Vihar
- 5. Bank Address & Phone Number: 13/14, Sri Balaji Shop,Pocket II, Mayur Vihar Phase- I, New Delhi 110091 (India); Tel: 22750372, 22753401. Email: mayurvihar.newdelhi@bankofindia.co.in
- 6. MICR Code: 110013045
- 7. Branch Code: 6043
- 8. IFSC Code: BKID0006043 (used for RTGS and NEFT transactions)
- 9. Swift Code: BKIDINBBDOS
- 10. Beneficiary Contact No. & E-mail ID: 91-11-22754205, 45796900, E-mail: redflowerppl@vsnl.net

**Online** You can now renew online using our RFPPL renewal website. Visit www.rfppl.co.in and enter the required information and than you will be able to pay online.

Send all Orders to: **Red Flower Publication Pvt. Ltd.**, 48/41-42, DSIDC, Pocket-II, Mayur Vihar Phase-I, Delhi – 110 091(India). Phone: 91-11-22754205, 45796900, Fax: 91-11-22754205, E-mail: redflowerppl@gmail.com, Website: www.rfppl.co.in

# **Dermatology International**

#### Library Recommendation Form

If you would like to recommend this journal to your library, simply complete the form below and return it to us. Please type or print the information clearly. We will forward a sample copy to your library, along with this recommendation card.

#### Please send a sample copy to:

Name of Librarian Name of Library Address of Library

#### Recommended by:

Your Name/ Title Department Address

## Dear Librarian,

I would like to recommend that your library subscribe to the **Dermatology International**. I believe the major future uses of the journal for your library would provide:

1. useful information for members of my specialty.

2. an excellent research aid.

3. an invaluable student resource.

I have a personal subscription and understand and appreciate the value an institutional subscription would mean to our staff.

Should the journal you're reading right now be a part of your University or institution's library? To have a free sample sent to your librarian, simply fill out and mail this today!

Stock Manager

#### Red Flower Publication Pvt. Ltd.

48/41-42, DSIDC, Pocket-II, Mayur Vihar, Phase-I

Delhi - 110 091 (India)

Tel: 91-11-22754205, 45796900, Fax: 91-11-22754205

E-mail: redflowerppl@gmail.com, redflowerppl@vsnl.net

Website: www.rfppl.co.in

# **Dermatology** International

January - June 2016 Volume 1, Number 1

Original Articles	
Dermatological Care for All: A Perspective Pragya A Nair	7
Application of Digital Planimetry- A Novel Technique of Wound Measurement, in Diabetic Foot Ulcers (DFU) Pandey S., Chittoria R.K., Mohapatra D.P., Friji M.T., Dinesh K.S.	11
Case Reports	
Application of Laser in Ankyloglossia Release Babu P., Chittoria R.K., Pandey S., Mohapatra D.P., Friji M.T., Dinesh K.S.	17
Drug Induced Oral Erythema Multiforme: A Rare Case Report Aditi Agarwal, Sujatha G.P., Ashok Lingappa	21
Letter to Editor	
Application of Systemic Coolant in Laser Assisted Plastic Surgery and Dermatosurgery Pandey S., Chittoria R.K., Mohapatra D.P., Friji M.T., Dinesh K.S.	27
Guidelines for Authors	29

**Contents** 

## **Subscription Form**

I want to renew/subscribe international class journal "Dermatology International" of Red Flower Publication Pvt. Ltd.

## Subscription Rates:

6

Institutional: INR9000/USD900

Individual: Contact us

Name and complete address (in capitals):

Payment detail: Demand Draft No. Date of DD Amount paid Rs./USD

- 1. Advance payment required by Demand Draft payable to Red Flower Publicaion Pvt. Ltd. payable at Delhi.
- 2. Cancellation not allowed except for duplicate payment.
- 3. Agents allowed 10% discount.
- 4. Claim must be made within six months from issue date.

Mail all orders to Red Flower Publication Pvt. Ltd. 48/41-42, DSIDC, Pocket-II Mayur Vihar Phase-I Delhi - 110 091(India) Phone: 91-11-45796900, 22754205, 22756995, Fax: 91-11-22754205 E-mail: customer.rfp@rfppl.co.in, customer.rfp@gmail.com Website: www.rfppl.co.in

## Dermatological Care for All: A Perspective

Pragya A. Nair

#### Author Affiliation: Professor, Department of Dermatology and Venereology, Pramukhswami Medical College, Karamsad, Anand, Gujarat -388345.

Reprint Request: Pragya A. Nair, Professor, Department of Dermatology and Venereology Pramukhswami Medical College, Karamsad, Anand, Gujarat -388345. E-mail: drpragash2000@yahoo.com

#### Abstract

Rural India is hardly served by specialist doctors. The country uses enormous resources and finances to educate these doctors. With modernization and shift of focus from clinical dermatology to cosmetic or aesthetic dermatology, young doctors and specialist are driven to cities. Relevant and feasible policies need to drawn and implemented for the services to reach the rural masses. Dermatological societies and the doctors need to understand the social and moral obligations to contribute & support government in providing the service to rural India.

Keywords: Dermatology; Rural Area; Cosmetology.

Across the country the rural masses is very significant in number, and availability of specialist is handful. As skin disease have profound effect on individual and community, the government needs to define and implement, specific target oriented sustainable policies and guidelines to ensure that specialist care reaches rural population. The prevalence of skin disease in rural areas are alarming often can be under reported.

The access to resources and specialist is markedly, skewedly concentrated to urban and semi-urban areas. Majority of rural population in India about 60–70% has no direct or immediate access to

dermatologists. Verma S, in his article "Nonclinical challenges of Indian dermatology.", compares the rural and cities, addresses the issues of poverty, lack of awareness, and stress on the need of reforms in dermatology [2]. The staffing pattern of CHC's (Table 1) [1], there is no position available for dermatologists, when we know, that skin disease is rampant in the community. Probably, the condition is beyond the awareness of policy makers. It is not that a position should be created, question is even if it is created, how many takers will be there, when for existing post there are no takers, and lying vacant.

Personnel	Essential (No's)	Qualification
BLOCK Health Officer	1	Senior Most Specialist (Experience in Public health)
General Surgeon	1	MS/DNB (General Surgery)
Physician	1	MD/DNB (General Medicine)
Obst. & Gynaecologist	1	DGO/MD/DNB
Paediatrics	1	DCH/MD /DNB
Anaesthetist	1	MD/DNB/DA
Public Health Manager	1	MD(PSM)/DPH
Eye Surgeon	1	MD/MS/DNB
Dental Surgeon	1	BDS
General Duty MO	6	MBBS
General Duty MO of AYUSH	1	Graduate of AYUSH

Table 1: Staffing pattern of CHC's

We need to address this issues and a possible solution can be Teledermatology [3]. Success of Teledermatology depends on :

- 1. Motivation of the referring physician & the consulting dermatologists.
- 2. Govt policy and Protocols need to be in place for sending referral and consultation.

Government needs to address this issue by

- 1. Linking all community centre with tertiary care center or Medical colleges (can be via telemedicine).
- 2. Attract private practitioners as a means of expansion
- 3. As a compulsion of social professional responsibility, giving service to community, as the Government spends lakhs of Rupees and National resources in educating a MBBS & Post Graduate doctor. A study of AIIMS, New Delhi, published in 2013 by Verma et. al., calculated the total cost per student as 31.31 lakhs annually and 172.20 lakhs per course [4].

Practising for more than 15 years of dermatology at tertiary care hospital has its challenges, not always rosy, many times dreary, seeing around 120–150 patients in a days OPD, many a routine cases. Majority of patients are from lower economic to lower middle class, but significant number from middle class too.

Being a Tertiary care centre, often many patients come after they have tried out all the various "Pathies" and General Practitioners, the clinical condition would have worsened, often changed the appearance, and over and above patient come with a mindset for a "Quick Fix", that we doctors have a magic wand to make the disease disappear. But in reality we know, many dermatological conditions need prolonged treatment. So it can be frustrating to both parties, too.

Also being a Hospital run by Charitable trust, patient after trying out all private practitioners, when they approach us, they want everything free. "Nothing is Free". And we know dermatological medications, can in no way be considered cheap.

The prevalence of skin disease in rural areas are alarming often can be under reported. Rural people who develop dermatological disorders often do not seek speciality care because of multiple logistic factors like.

- 1. Accessibility of specialist
- 2. Cost of Treatment
- 3. Not aware of whom to consult.

- 4. Misguided by practitioner of various pathies.
- 5. Accommodation to the condition as age related.
- 6. Over the counter drugs

Common issues encountered which result in decrease in quality of life of patients :

- Awareness in patients, about whom to consult, which often results in patient reaching the centre with aggravated condition, disfigurement and decreasing the quality of life of the patient.
- 2. Awareness is lacking in general practitioner due to lack of knowledge of the conditions.
- 3. General practitioner not referring the patient to specialist due to fear of loss of patient.
- Another big issue is indiscriminate use of Steroids by GP's, as a 'QUICK FIX' for many condition

These issues, Questions need to be addressed, which we all are surely aware off, which defy easy solution, but we need to address it time and again till a definite amicable solution is achieved.

Medical Council of India regulations need to emphasise more on Clinical Dermatology rather than Medical technologies, which keep changing every six month, you cannot run after it, then there will be only accumulation of Junk, waste. Question is why they are only advocating technology, which essentially benefit only the industries. Every budding dermatologists wants to go for LASER, how many patient can afford the treatment, is it the only method. And 80% of work is cosmetic, it is a sorry state of affair, degrading oneself from Dermatologists to Cosmetician, waste of 9–10 years of medical education, a vocational technology course can be developed which will increase employment.

Clinical Dermatology is actually neglected. Skin is the largest organ of the body but it has become an optional subject. Is it a redundant organ like APPENDIX, that you can have a body without skin. Then why in internship, Dermatology has become optional, an elective subject. In the final year MBBS, Dermatology is part of Medicine paper, what is the weight-age as good a 'NIL', and who accesses it, Dermatologist or General Medicine. How can we expect the GP's, who usually will be MBBS, to correctly diagnose and give appropriate treatment. The association of dermatologists needs to address this issue and repeatedly bang on the door of policy makers till it open up.

When issues involve diverse group of people, Policy Maker, Implementing authorities, Health care provider and the patient, it defy easy solution, but bold steps need to be taken to solve it.

Dermatological associations & societies need to take active part in education of the masses, by creating brochure/pamplets in all major Indian languages for common dermatological problem, to educate the community. It can offer services to support the Govt. and make the policy makers aware of the issues and help them to plan and direct the policy. There is a urgent need to pursue with MCI to give dermatology its due. The dermatological societies can create database of dermatological conditions prevalent across the country. As dermatologists we can offer our services to community at least via – Teledermatological modality

The Health policy makers must emphasise more on Clinical Dermatology. Dermatology posting in internship should be mandatory for 2 weeks in MBBS, with definite learning objectives. There is a need to bring in policies and training programmes for GP's. There is a need to create means and accessibility to specialist closer to home. There is a need to develop protocol for referral through telemedicine. There is need for accountability of spending on creating doctors and providing health care, in terms of accessibility and service provided to the masses.

To conclude, Rural people who develop dermatological disorders often do not seek speciality care because of multiple logistic and economic factors. The major cause of morbidity in rural patients are due to lack of specialist, accessibility (distance) of specialist, lack of knowledge, negligence, acceptance of disease as a normal course of aging, cost of treatment and non-compliance to treatment due to prolonged course of treatment. The vision of "HEALTH FOR ALL" is a distant dream, more realistic and that which is achievable, is "HEALTH CARE FOR ALL".

#### References

- Indian Public Health Standards (IPHS) Guidelines for Community Health Centres, Revised 2012. Directorate General of Health Services, Ministry of Health & Family Welfare, Government of India. http://health.bih.nic.in/docs/guidelines/ guidelines-community-health-centres.pdf (Accessed on 30<sup>th</sup> May 2016).
- Verma S. Nonclinical challenges of Indian dermatology – cities vs. villages, poverty, and lack of awareness. International Journal of Dermatology, 2007; 46(Suppl.2): 42 – 45.
- NairAR, NairPA.Teledermatology: a possible reality in rural India. International Journal of Dermatology. 2015; 54: 375–376.
- Verma R, Gupta SK, Satpathy S, Kant S, Chumber S, Deka RC. Determination of the Cost of Training of Undergraduate Medical (MBBS) Student at All India Institute of Medical Sciences, New Delhi, India. Int J Res Foundation Hosp Healthc Adm. 2013; 1(1): 1-7.

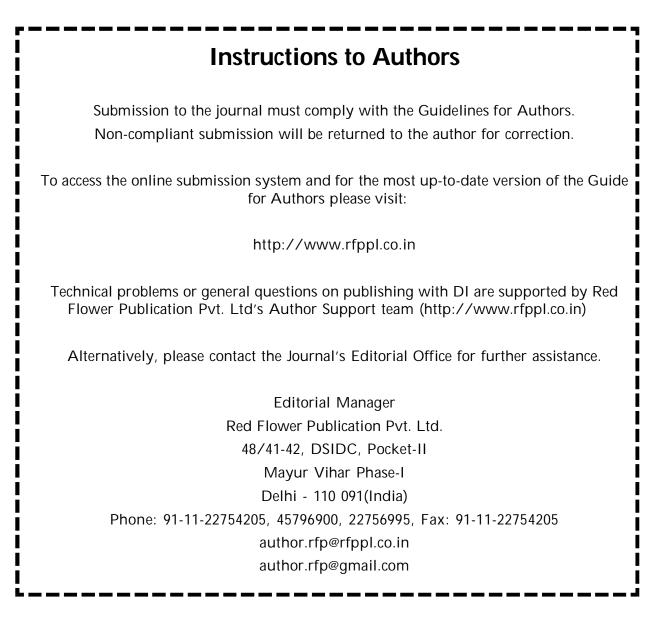

## Application of Digital Planimetry: A Novel Technique of Wound Measurement, in Diabetic Foot Ulcers (DFU)

Pandey S.\*, Chittoria R.K.\*\*, Mohapatra D.P.\*\*\*, Friji M.T.\*\*\*, Dinesh K.S.\*\*\*

#### Abstract

#### Author Affiliation:

\*Senior Resident, \*\*Head, \*\*\*Associate Professor, Department of Plastic Surgery, Jawaharlal Institute of Postgraduate Medical Education and Research (JIPMER) Pondicherry India-605006

Reprint Request: Ravi Kumar Chittoria, Head, Department of Plastic Surgery Jawaharlal Institute of Postgraduate Medical Education and Research (JIPMER) Pondicherry India-605006. E-mail: drchittoria@yahoo.com Diabetic foot ulcer is almost always associated with reconstructive challenges because of associated morbidities. Involvement of multiple systems and organs makes the disease more complex in nature hence a multidisciplinary team approach is required for its management. Owing to raised blood sugar, micro angiopathy and neuropathy the healing is usually delayed and prolonged wound bed preparation is needed before definitive reconstruction. Wound assessment is mandatory in such long duration wounds to continue or change the treatment plan according to the response of the wound. Subjective assessment of wound may not be an accurate measurement of the wound response hence an objective and accurate assessment technique is mandatory for monitoring the wound behavior. Through this article we present role of digital planimetry as an effective and accurate technique for wound measurement in diabetic foot ulcer.

Keywords: Diabetic; Wound; Digital Planimetry.

#### Introduction

Incidence and prevalence of diabetes is found to be increasing due to changing life and increase in sedentary life style. Almost 25% of patients diabetes are affected with foot ulceration during their lifetime [1]. According to WHO 32 million people had diabetes in the year 2000 [2,3] while 69.9 million Subjects are predicted to be affected by the year 2025 (Figure 1).

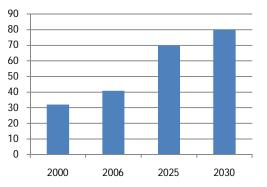

Fig. 1: Estimated number of diabetics in India (in millions) © Red Flower Publication Pvt. Ltd. Diabetes mellitus is the most common cause of Charcot neuropathy which is preventable by awareness, careful observation and planned treatment hence a well organized multidisciplinary team approach can not only prevent the condition to occur but also can provide effective treatment plans to avoid dreaded complications like disability or even amputation [4,5,6].

According to Chennai Urban Population Study (CUPS) and CURES the prevalence of coronary artery disease is higher in diabetics as compared to non diabetics (21.4 per cent and 9.1 per cent respectively). Increased thickness of carotid intima and medial thickness as well as increase in the number of components of metabolic syndrome causes serious complications in diabetes. Similarly the prevalence of peripheral vascular disease (PVD) is also high in diabetics as compared to non diabetics (6.3 per cent and 2.7 per cent respectively), and these figures are lower than the prevalence reported in western populations. DFU can be classified as Neuropathic, Ischemic, or Neuroischaemic depending on the involvement of nervous system, vascular system or both, respectively [7]. Wound related complications of diabetes can impact significantly on social, mental, physical, psychological and economical prospective. Careful wound management protocol with effective techniques of wound measurement can prevent serious complications and hence can improve patient's quality of life. Through his article we would like to emphasize on use of digital planimetry as an effective technique of wound measurement.

#### Methodology

This study was conducted in the department of plastic surgery, JIPMER, Pondicherry, India. This is a retrospective study done during the period of March 2013 to June 2013. 12 cases of diabetic foot were analyzed in whom digital planimetry was used as a technique for wound measurement during the process of wound bed preparation. Ulcer was categorized (neuropathic/ ischemic/ neuroischemic), wound was graded according to Wagner's grading system [8].

Thorough limb examination was performed. Documentation of ulcer was done according to digital planimetry software at the time of presentation and was repeated weekly to access the condition of the wound [15].

After thorough initial workup and documentation, wound bed preparation was started along with other treatments related to primary pathology. We used TIME concept for systematic and and step wise wound bed preparation (Figure 2) [9].

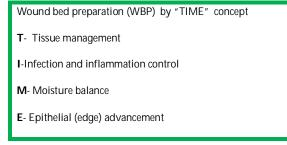

#### Fig. 2: TIME concept of WBP

Radiofrequency and Hydrojet technologies [10] were used for Surgical and nonsurgical debridement was done for all wounds. Dressing modalities were chosen according to the wound status. Biological dressings, silver dressings, absorbent dressings and negative pressure dressings were various modalities used for wound cover. Weekly or SOS (depending on soakage and need of change of dressing) wound assessment was done and documented. We used

digital planimetry for wound measurement. We followed the procedure described by Shetty R. et al [11] for calculation of wound surface area by using image J software, the procedure of calculation of wound area was as follows-

Step1- wound was cleaned to define the surroundings.

Step 2- Sterilized grid of 4x4 cm area was kept along the side of the wound (Figure 3, 4)

Step 3- Good quality photograph was taken and saved to the computer. The photograph was analyzed using Image J<sup>™</sup> free open source software (Figure 5).

Step 4- The edges of the wound were marked and area was calculated. As the area of grid was known i.e. 16 cm2 the number of pixels falling under the square marker and the marked wound were calculated (Figure 6, 7).

Step 5- wound area was calculated according to following formula

Area of wound = 16 (wound measurement/grid measurement)



Fig. 3: Sterile grid used for digital planimetry



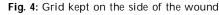

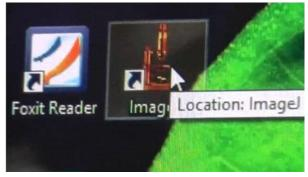

Fig. 5: Image J software being used

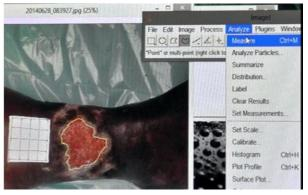

Fig. 6: Wound edge outlined

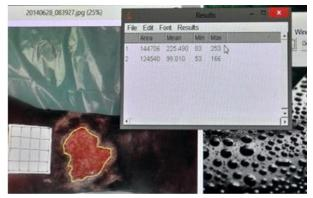

Fig. 7: Wound area being calculated

#### Result

Twelve patients were included in this study. The mean age was 49.16 years with male to female ratio of 6:1. In 7 patients (58.33%) blood sugar was uncontrolled. The most common co-morbidity was anemia, in 8 patients (66.66%), followed by hypertension, in 5 patients (41.66%) and 3 Patients (25%) were found to have associated renal diseases. Osteomyelitis was present in 2 patients (16.66%). The most common etiology was spontaneous, in 7 patients (58.33%) and next most common etiology was trivial trauma, in 4 patients (33.33%). Most common site of wound was distal foot. Mean duration of wound was 11.75 weeks. 9 Patients (75%) were on injectable

insulin and 3 patients (25 %) were on oral hypoglycemic drugs. 1 patient (8.33 %) presented with associated cellulitic changes. Image J was used in all wounds for area measurement. The most common organism grown in tissue culture was pseudomonas, in 4 cultures (33.33%). Methicillin Resistant Staphylococcus Aureus (MRSA) was positive in 1 case (8.33 %). The average duration of systemic antibiotic was 10 days to 3 weeks. The mean duration of wound bed preparation (WBP) was 3.83 weeks.

Autologous Platelet Rich Plasma (APRP) was given in all the 12 cases (100 %). Autologous Lipoaspirate Therapy (ALAT) was used in 2 patients (16.66 %), Autologous Bone Marrow Aspirate Therapy (ABMT) was used in 2 patients (16.66%) and External Tissue Expansion Wound Closure (ETEWC) using rubber bands and hooks were used in 1patients (8.33%) (Figure 11a, b). In 2 patient wound was reconstructed with reverse Sural artery flaps (Figure 12) In one patient Wounds was reconstructed with split thickness skin graft (SSG) (Figure 13a, b) while in 9 patients wound was managed without any surgery (Figure14a, b, c). Average duration of wound healing was 10 weeks. No complications were noted in 6 months follow up period (Table 1).

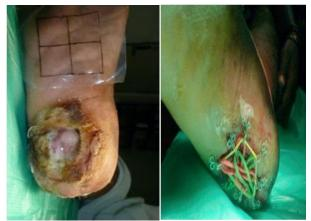

Fig. 11a: Pre operative

Fig. 11b: ETEWC

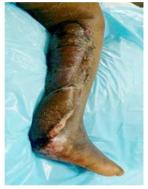

Fig. 12: Reverse Sural artery flap

-0/V         Disial         8 weeks         30         6 wets         30         6 weeks         30         6 weeks         31         5 weeks         30 $-0$	S. NO.	AGE/GEN DER		SITE DURATION BJ STORE	BJ STORE	WOUND MEASUREM ENT	ORGANISM CO OSTEOM GROWN MORBIDI YELITIS TY	CO MORBIDI TY	OSTEOM WBP YE LITIS	WBP	Method of wound measurement	DURATION OF ANTIBIOTI CS	DURATION DURATION APR OF OF NPWT P ANTIBIOTI CS		ALA	ABMA T	ABMA SURGER T Y
	-	40 yr/M	Distal third of foot	8 weeks	30	6×4 cm	E. coli, staph aureus	Anemia, HTN	2		Digital olannimetry(DP)	5 WK	5 wk	yes	No No	٩ ۷	Ĩ
45M         Disal         12 weeks         24         3-3.5 cm         Readformed         Armia         No         Seve. (Basic)         Yes         Yes </td <td>2</td> <td>35/M</td> <td>Distal third of foot</td> <td>6 weeks</td> <td>36</td> <td>4.5×7 cm</td> <td>sterile</td> <td>lin</td> <td>0</td> <td>4 wk</td> <td>DP</td> <td>3 WK</td> <td>4 wk</td> <td>Yes</td> <td>No</td> <td>No</td> <td>Ē</td>	2	35/M	Distal third of foot	6 weeks	36	4.5×7 cm	sterile	lin	0	4 wk	DP	3 WK	4 wk	Yes	No	No	Ē
	ŝ	45/M	Distal third of foot	12 weeks	24	3×3 cm	Pseudomona s	Anemia	2	5 wk	DP+BJ(Bates jensin) Score	4 wk	5 WK	Yes	Yes	Yes	ΪZ
56/M       Distal       21 weeks       26 $35\cdot3.5$ m $F_{11}N$ $F_{12}N$ $T_{14}N$ $T_{$	4	45/M	heel	16weeks	28	2.5×5 cm	sterile	Anemia	ou	week s	DP	3 wk	3 wk	Yes	No	No	lin
	2	56/M	Distal third of foot	21 weeks	26	3.5×3.5 cm	Pseudomona s	Anemia, HTN	yes	4 wk	DP+BJ Score	12 wk	4 wk	Yes	No	No	N
	6	50/M	Al and third of foot		30	18×8 cm	E. coli	Anemia, Hypo proeinemi a	yes	4 wk	DP+BJ Score	10 wk	4 wk	Yes	yes	Yes	regional ? ap
5.7 M  Distal for third of foot of foot third of foot of foot of foot third of foot of foo	7	48/M	Distal third of foot	20 weeks	29	5×5 cm	MRSA	Anemia, HTN, MRO	yes	5 wk	DP	10 wk	5 wk	Yes	No	No	Z
56/M       Distal tweeks       27       4x4cm       sterile       HTN, no       2 wk       DP       4 wk       2 wk       Yes       No       No         of foot of foot third       of foot of foot third       0       10 weeks       25       3.5.3.5.cm       Pseudomona       Anmia, no       4 wk       2 wk       Yes       No       No         48/M       Distal third       0       10 weeks       2       3.5.3.5.cm       Pseudomona       Anmia, no       4 wk       2 wk       Yes       No       No         0 foot third       0 foot       s       HTN       no       3 wk       DP       4 wk       3 wk       Yes       No       No         52/M       heel       12 weeks       28       4.5.5.cm       No       No       No       No       No         52/M       heel       12 weeks       28       4.5.5.cm       E.coli       ni       No       Weeks       Yes       No       No         52/M       heel       12 weeks       28       4.5.5.cm       E.coli       ni       No       Weeks       Yes       No       No         52/M       heel       12 weeks       28       4.5.5.cm       E.coli	œ	55/M	Distal third of foot	6 weeks	25	4.5×4 cm	Staph aureus	lic	оц	3 wk	ЪР	2 wk	3 wk	Yes	No	No	ΠZ
48/M       Distal       10 weeks       25       3.5.3.5 cm       Pseudomona       Anmia,       no       4 wk       Ves       No       No         third       of foot       s       HTN       s       HTN       S       8 weeks       28       4.4 cm       Pseudomona       Anemia,       no       4 wk       Yes       No       No         60/M/M       heel       8 weeks       28       4.4 cm       Pseudomona       Anemia,       no       3 wk       DP       4 wk       Yes       No       No         52/M       heel       12 weeks       28       4.5 x5 cm       E. coli       nil       no       week       DP       4 wk       Yes       No       No         52/M       heel       12 weeks       28       4.5 x5 cm       E. coli       nil       no       week       DP       4 wk       yes       No       No         52/M       heel       12 weeks       28       4.5 x5 cm       E. coli       nil       no       week       DP       Hw       yes       No       No	6	56/M	Distal third of foot	4 weeks	27	4×4 cm	sterile	HTN, MRO	оц	2 wk	DP	4 wk	2 wk	Yes	No	No	Z
60/M/M heel 8 weeks 28 4×4 cm Pseudomona Anemia, no 3 wk DP 4 wk 3 wk Yes No No s HTN, 0 MRO 52/M heel 12 weeks 28 4.5×5 cm E. coli nil no week DP+BJ Score 3 wk yes No No s	0	48./M	Distal third of foot	10 weeks	25	3.5×3.5 cm	Pseudomona s	Anemia, HTN	оц	4 wk	DD	3 wk	4 wk	Yes	No	No	Z
52/M heel 12 weeks 28 4.5×5 cm E. coli nil no week DP+BJ Score 3 wk 4 wk yes No No s	<del></del>	60/M/M	heel	8 weeks	28	4×4 cm	Pseudomona s	Anemia, HTN, MRO	оц	3 wk	dO	4 wk	3 WK	Yes	No	No	graft
	2	52/M	heel	12 weeks	28	4.5×5 cm	E. coli	lin	ou	week s	DP+BJ Score	3 wk	4 wk	yes	No	No	? ap

Pandey S. et. al. / Application of Digital Planimetry- A Novel Technique of Wound Measurement, in Diabetic Foot Ulcers (DFU)

Table Case summary

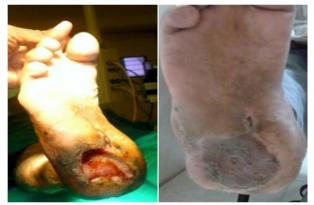

Fig. 13a: Preoperat ive

Fig. 13b: SSG

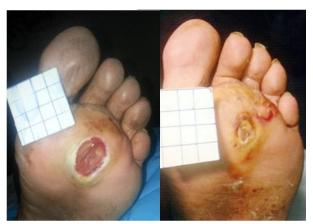

Fig. 14a: Distal foot ulcer

Fig. 14b: After debridement

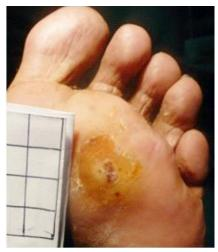

Fig. 14c: Wound healed

#### Discussion

Wound measurement is an important step in its management. It helps the clinician in understanding the behavior of the wound and to take necessary actions to prevent the increment and enhance the healing. Wound measurement gives an idea for deciding the current treatment efficacy and for changing/stepping up the current treatment.

#### Need for Accurate Wound Measurement

Wound measurement is an integral part of management. Any increase or decrease in wound area indirectly provides information about wound healing or efficacy of current treatment. Continuation of ineffective treatment plan and hence prolonged hospital stay can be avoided by tracking the wound correctly. Hence an objective technique of accurate measurement and documentation is needed for wound management.

#### Image J Versus Traditionally used Methods

Traditionally used wound measurement techniques are photographic record comparison, ruler method, graph methods. Ruler method can give false high measurements when wound area is calculated by multiplying length and width, especially in irregular wounds. Graphical method provides nearly accurate results but is very cumbersome for regular use. Clinical photography is being used by most of the plastic surgeons as a part of record keeping and tracking the progress of the disease/wound. This is relatively simple and easy method but being a subjective assessment, documentation is not possible for the use of further visits [12,13]. Bates-jenson wound scoring system is another tool used by clinician in modern practice <sup>14</sup>. It gives satisfactory information about the nature and severity of wound but calculation of accurate wound area is lacking.

A study conducted by Mayrovitz HN showed efficacy of computerized planimetry in wound measurement [15]. Another study conducted by Wang Y showed comparison of digital planimetry and other methods. They found digital planimetry as an effective alternative [16].

Image J is an easy, freely available and effective tool for measurement of wound surface area in clinical practice. However inability of three dimensional measurements is disadvantage of this technique. Diabetic foot ulcer is one of the commonest forms of cutaneous ulcer in India. The DFU needs multidisciplinary approach and usually takes relatively longer duration for management due to associate co morbidities and complications. Sometimes patients are not fit for anesthesia and surgery due to associated co morbidities. Hence wound measurement plays an important role in management of DFU. Accurate measurement and careful approach can prevent serious complications, deformities, disabilities and limb loss in patients with diabetic foot ulcer. Through this article we are highlighting the use of image J software as an effective tool for wound measurement in DFU. However a large sample size, controlled study would be helpful for more significant results.

#### Conclusion

Image J is a simple, easy and cost effective technique of accurate wound management in diabetic foot ulcer.

Conflicts of interest - None

#### Source of funding - None

Disclosures - None

#### References

- Singh N, Armstrong DG, Lipsky BA. Preventing foot ulcer in patients with diabetes. JAMA. 2005; 293: 217-228
- Wild S, Roglic G, Green A, Sicree R, King H. Global prevalence of diabetes: Estimates for the year 2000 and projections for 2030. Diabetes Care. 2004; 27: 1047-53.
- Sicree R, Shaw J, Zimmet P. Diabetes and impaired glucose tolerance. In: Gan D, editor. Diabetes Atlas. International Diabetes Federation. 3rd ed. Belgium: International Diabetes Federation. 2006; p. 15-103.
- 4. Assal JP, et al. Patient education in diabetes. In: Recent Trends in Diabetic Research, Stockholm:

Almqvist and Wiksel International. 1982; 276-89.

- 5. Thomson FJ, et al. A team approach to diabetic foot care: the Manchester experience. Foot 1991; 1: 75-82
- 6. Boulton AJM. The diabetic foot: from art to science: the 18th Camillow Golgi lecture. Diabetologia. 2004; 47: 1343-1353.
- 7. International Working Group on the Diabetic Foot. International consensus on the diabetic foot and practical guidelines on the management and the prevention of the diabetic foot. Amsterdam, the Netherlands, 2011.
- 8. Wagner FW Jr. The dysvascular foot: a system for diagnosis and treatment. Foot Ankle. 1981; 2: 64–122.
- Chittoria RK, kumar P, Bajaj SP, Singh AK, Gupta DK. General clinical guidelines for wound management: redefining acronym SWCR. Journal of SWCR. 2014; 7(1): 2-7.
- 10. Luedtke-Hoffmann KA, Schafer DS. Pulsed lavage in wound cleansing; Phys Ther. 2000; 80(3): 292-300.
- 11. Shetty R, H. Sreekar, Lamba S, Gupta A. A novel and accurate technique of photographic wound measurement: Indian J Plast Surg. 2012 May-Aug; 45(2): 425–429.
- Haghpanah S, Bogie K, Wang X, Banks P, Ho CH. Reliability of electronic versus manual measurement techniques. Arch Phys Med Rehabil. 2006; 87: 1396–402.
- 13. Majeske C. Reliability of wound surface area measurements. Phys Ther. 1992; 72: 138–41.
- Bates-Jensen B M. The Pressure Sore Status Tool a few thousand assessments later. Advances in Wound Care. 1997; 10(5): 65-73.
- 15. Mayrovitz HN, Soontupe LB. Wound Areas by computerised Planimetry of digital Images. Adv Skin Wound Care. 2009; 22: 222–29.

## Application of Laser in Ankyloglossia Release

Babu P.\*, Chittoria R.K.\*\*, Pandey S.\*, Mohapatra D.P.\*\*\*, Friji M.T.\*\*\*, Dinesh K.S.\*\*\*

#### Author Affiliation:

\*Senior Resident ,\*\*Head, \*\*\*Associate Professor, Department of Plastic Surgery, Jawaharlal Institute of Postgraduate Medical Education and Research (JIPMER) Pondicherry India-605006.

Reprint Request: Ravi Kumar Chittoria, Head, Department of Plastic Surgery Jawaharlal Institute of Postgraduate Medical Education and Research (JIPMER) Pondicherry India-605006. E-mail: drchittoria@yahoo.com

#### Abstract

Ankyloglossia is a developmental condition wherein there is a short lingual frenulum that causes restricted mobility of the tongue. It results in feeding problems, speech abnormalities and dental caries. Various methods of ankyloglossia release have been used over the years. These procedures can be simple snipping of the band, or release by V Y Plasty or Z Plasty. One of the main problems associated with the release is bleeding from the mucosa leading to obscuration of the surgical field. Sometimes severe hemorrhage from the sublingual veins can lead to respiratory distress. Thus we have described a safe way of ankyloglossia release using the diode laser which provides excellent hemostasis.

Keywords: Ankyloglossia; Diode Laser; Z Plasty.

#### Introduction

Ankyloglossia is derived from the Greek words 'agkilos' meaning curved and 'glossa' meaning tongue [1]. It was first described by Wallace [2] who defined it as a condition in which the tongue does not protrude beyond the lower incisor teeth due to a short frenulum linguae often containing scar tissue. It is a developmental condition wherein there is a short, thick and tight frenulum linguae that restricts the movement of the tongue.

The prevalence of Ankyloglossia varies with the population examined from 0.2% to 5% [3]. It can appear sporadically or be associated with various syndromes like Smith-Lemli-Opitz syndrome [4], Orofacial digital syndrome, Beckwith Weidman syndrome, Simpson-Golabi-Behmel syndrome [5] and X linked cleft palate. It has various clinical implications like feeding difficulties in infancy, speech abnormalities and dental caries. Due to the abnormal appearing tongue and associated speech abnormality, older children may develop reduced self esteem.

The condition is classified based on the length of

the free tongue, according to Kotlow's classification [6] into the following classes.

- 1. Normal range of free tongue > 16mm
- 2. Class I: mild ankyloglossia = 12-16mm
- 3. Class II: moderate ankyloglossia = 8-11mm
- 4. Class III: sever ankyloglossia = 3-7mm Class IV:
- 5. Complete ankyloglossia < 3mm

Various treatment modalities have been described for the condition. These include simple snipping, frenotomy or frenectomy. The procedure can be performed under local anesthesia or short general anesthesia. The release is usually performed using a scalpel or bipolar cautery. Of late, Erbium or Nd YAG lasers are also being used in its treatment.

One of the problems that occur during ankyloglossia surgery is bleeding from the sublingual veins. This in turn can cause aspiration of blood and respiratory complications intraoperatively. Here we describe a case wherein ankyloglossia release was performed using diode laser which resulted in very minimal bleeding saving precious surgery time and providing a clean surgical field.

#### **Case Report**

A three year old girl child presented to the Plastic Surgery Department in JIPMER, Pondicherry, with the complaints of inability to fully protrude the tongue out since birth and inability to pronounce a few words, noticed by the parents when the child was 2 years of age.

On examination, it was found that the child had a short, thick, tight frenulum on the undersurface of the tongue causing Ankyloglossia (Figure 1). She was able to protrude her tongue out just beyond the lower lip (Figure 2).

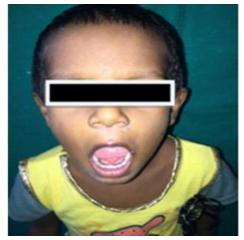

Fig. 1: Short, thick, tight frenulum noticed on the ventral surface of tongue

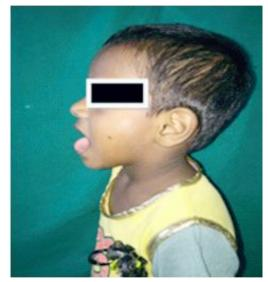

Fig. 2: Picture showing limited protrusion of tongue

On protrusion of the tongue, a median furrow was noticed on the dorsal surface of the tongue. On asking the child to touch the roof of the mouth with her tongue, she was unable to do so because of the tight frenulum (Figure 3).

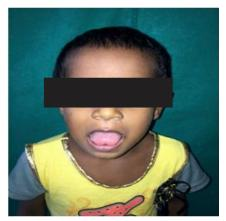

Fig. 3: Picture showing furrow on the dorsal surface of the tongue

On speech assessment it was found that the patient had difficulty in pronouncing the sounds 'ta', 'da', 'la', 'zha'. Patient did not have any feeding difficulties. The patient underwent routine preoperative assessment and was declared fit for surgery under General anesthesia (GA). She was posted for Ankyloglossia release by Z Plasty under GA. Nasal intubation was done and the throat packed with wet saline gauze. The patient was position in Rose position. A stay suture was taken in the tip of the tongue. The planned incision line was marked on the undersurface of the tongue. A solution of dilute adrenaline was infiltrated on the planned incision line. After ensuring adequate safety measures, the incision for Ankyloglossia release was made with a diode laser probe with power setting of 2W and frequency of 850nm (Figure 4). After the mucosal incision was made it was noticed that the bleeding was very minimal and the surgical field was clear.

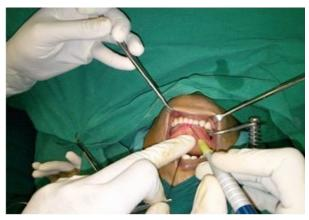

Fig. 4: Diode laser assisted mucosal incision being made

Further dissection was carried out with scissors and the Z Plasty was done. After ensuring adequate release, the flaps were transposed and sutured (Figure 5).

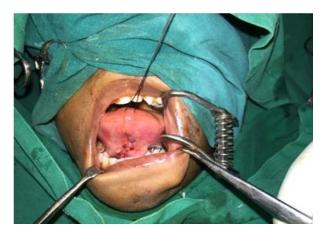

Fig. 5: Completed procedure

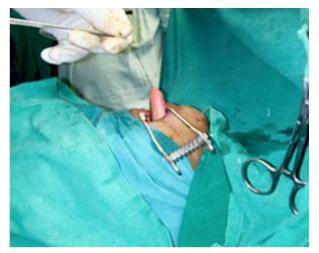

Fig. 7: Post op picture

Postoperatively, the patient did not have any complications. She was discharged on post op day1. Follow up was carried out for a period of 6 months with no complications noted.

#### Discussion

There are many modalities of treatment of ankyloglossia. These range from simple snipping of the band to frenotomy and frenectomy. Among various frenectomy procedures, Z Plasty is said to have the least recurrence and improved articulation compared to the other forms of release. During the release procedure, one common complication faced by the surgeon is bleeding from the mucosal surface. If the bleeding becomes excessive it could compromise the airway of the patient.

The diode laser was introduced into the field of dentistry and oral surgery in the mid 90s. The electric current is the pump source which produces photons which is conducted through a laser active medium. This laser works at three wavelengths 810, 940, 980 nm. It is small in size, easy to use with a relatively low cost when compared to other lasers which attracts its widespread use [7]. The diode laser has an added advantage of being conveyed through a fiber which serves as the working tip at the end of the hand piece. The use of flexible, length-adjustable optical fiber also enables efficacious irradiation [8].

Using lasers in oral surgery has many added advantages. There is disinfection of the field, precision in the incision made with minimal damage to the surrounding tissue, hemostasis, reduced post op pain and edema thus causing greater post operative comfort to the patient [9]. The laser assisted procedure is very quick to perform sometimes taking just 2 to 3 minutes. It can be done under local anesthesia, sometimes eliminating the need for suturing the wound [10]. Some authors have advocated its use even without the need for needle infiltration of the local anesthetic. However the settings needed to perform the procedure without causing pain to the patient will cause a delay in the total time taken to complete the procedure [10].

#### Conclusion

Through this case report we would like to state that diode laser can be used for all patients with ankyloglossia for release by any method. It provides a clean, bloodless field reducing precious time under General anesthesia. Reduced bleeding also decreases the respiratory complications associated with the condition. Hence it is a safe and highly efficacious method of ankyloglossia release.

Conflicts of Interest - None Source of Funding - None Disclosures - None

#### References

- Chaubal TV, Dixit MB. Ankyloglossia and its management. Journal of Indian Society of Periodontology. 2011; 15(3): 270-272.
- 2. Wallace AF. Tongue tie. Lancet. 1963; 2: 377-8.
- Darshan HE, Pavithra, PM. Tongue Tie: From Confusion to Clarity-A Review. International journal of dental clinics. 2011: 3(1): 48-51.
- Meinecke P, Blunck W, Rodewald A, Opitz JM, Reynolds JF. Smith Lemli Opitz syndrome. American Journal of Medical Genetics. 1987; 28(3): 735-9.

- Braybrook C, Doudney K, Marçano ACB, Arnason A, Bjornsson A, Patton MA, Goodfellow PJ, Moore GE, Stanier P. The T-box transcription factor gene TBX22 is mutated in Xlinked cleft palate and ankyloglossia. Nature Genetics. 2001; 29(2): 179-83.
- Kotlow L. Ankyloglossia (tongue-tie): a diagnostic and treatment quandary. Quintessence International. 1999; 30(4): 259-62.
- Azma E, Safavi N. Diode Laser Application in Soft Tissue Oral Surgery.Journal of Lasers in Medical Sciences. 2013; 4(4): 206-211.
- 8. Desiate A, Cantore S, Tullo D, Profetta G, Grassi FR,

Ballini A. 980 nm diode lasers in oral and facial practice: current state of the science and art. Int J Med Sci. 2009; 6(6): 358–64.

- 9. Rui MJ, Luiz AG, Igor HS, Alessandra AC, Jair CL. Labial frenectomy with Nd:YAG laser and conventional surgery: a comparative study. Lasers in Medical Science. 2015; 30(2): 851-856.
- Kafas P, Stavrianos C, Jerjes W, et al. Upper-lip laser frenectomy without infiltrated anaesthesia in a paediatric patient: a case report. Cases Journal. 2009; 2: 7138.

## Drug Induced Oral Erythema Multiforme: A Rare Case Report

Aditi Agarwal\*, Sujatha G.P.\*\*, Ashok Lingappa\*\*\*

#### Author Affiliation:

\*PG Student ,\*\* Professor, \*\*\* Professor and Head, Dept. of Oral Medicine and Radiology, Bapuji Dental College and Hospital, Davangere.

Reprint Request: Aditi Agarwal, PG Student, Dept. of Oral Medicine and Radiology, Bapuji Dental College and Hospital, Davangere, Karnataka 577004 E-mail: draditiagarwal@yahoo.co.in

#### Abstract

Erythema multiforme (EM) is an acute, self- limited, inûammatory disease of the skin and mucous membranes involving oral mucosa most often, although other mucosal surfaces, such as the genitalia may also be involved Oral lesions are often an important component of the clinical picture and are occasionally the only component, making it important to identify and distinguish them from other ulcerative disorders, for early management and preventing subsequent more severe form. Oral erythema multiformeis often triggered by HSV infections and rarely by adversedrug reactions. This article highlights one such case of drug induced erythema multiforme with a detailed review of literature.

**Keywords:** Oral Erythema Multiforme; Ulcerations; Vesiculobullous; Drug Induced.

#### Introduction

Erythema multiforme (EM) is an acute, self-limited, inûammatory disease of the skin and mucous membranes involving oral mucosa most often, although other mucosal surfaces, such as the genitalia may also be involved [1]. It is a clinical conundrum, the name of which means multiple forms of redness and reflects the broad morphological spectrum of the lesions. The lesion appears mostly as symmetrical papules, later developing into "target" or "iris" lesions with an erythematous periphery and a central zone of necrosis. Other characteristic features include bullae and vesicles. The lesions usually appear bilaterally on the dorsal surfaces of the hands and feet. The oral lesions appears typically as inflammation accompanied by rapidly rupturing vesicles and bullae [2]. Based on the severity and the number of mucosal sites involved, the disease has been subclassified into EM minor and major. EM minor shows ulcerations involving a single mucosal site with typical skin target lesions. EM major shows ulcerations involving more than one mucous membrane with skin target lesions. These lesions can

© Red Flower Publication Pvt. Ltd.

be triggered by HSV infections or adverse drug reactions [3]. Since the oral lesions, crusted erosions on the lips or intraoral ulcerations and erosions, are often an important component of the clinical picture and are occasionally the only component, it is important to identify and distinguish them from other ulcerative disorders involving oral cavity for early management and preventing subsequent more severe form [4]. This article reports a case of drug induced oral EM.

#### **Case Report**

A 50 year old male reported the department with a complain of pain and ulcerations in oral cavity since last one week. History of present illness revealed that patient first experienced pain especially in throat and jaw region which was insidious in onset, continuous, moderate in intensity with no aggravating or reliving factors. Two days later he developed ulcerations which first started over lower lip and later involved complete oral cavity. He was also having difficulty in swallowing. There was no history of fever and

other symptoms associated with it. Patient also gave history of intake of tab ibuprofen 400 mg twice daily for two days before initiation of symptoms. Past medical history revealed he was known case of hypertension since last 8 years and was taking tab Amcard-5 (Amliodipine) once daily. He was also having psoriasis since last 11 years for which he was applying clobetasolproprinionsalicyclic acid topically and since last 6 months was taking tab Neotrexate once daily. He was also gave history of smoking since last 20 years 10-8 cigarettes per day. General physical examination revealed skin lesions(Figure 1). Extraoral examination showed bloody encrustations over lower lip (Figure 2).

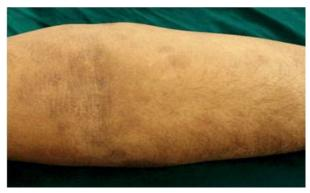

Fig. 1: Skin lesions

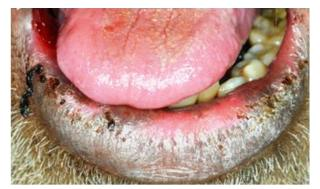

Fig. 2: Lower lip

Lymph node examination showed palpable right and left submandibular lymph nodes which were tender, soft in consistency, mobile.

In intraoral examination, soft tissue examination revealed multiple erosions and diffuse erythema over lower labial mucosa, left and right buccal mucosa, posterior soft palate (Figure 2). Multiple ulcerations were also present over lower labial mucosa and right buccal mucosa of size 1x2cm, having irregular shape, erythematous margins and bleeding floor. On palpation it was tender with soft base. Solitary unrupturedbulla was seen over upper labial mucosa (Figure 3).

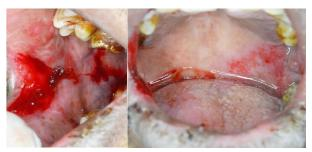

Fig. 3: Diffuse erythema and ulceration over buccal mucosa and soft palate

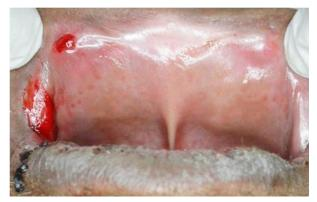

Fig. 4: bulla seen over upper labial mucosa

Hard tissue examination revealed normal compliment teeth with missing 16, 15, 47. Generalized attrition was present. Other findings were normal.

Provisional diagnosis of acute multiple ulcerative lesion was considered. Differential diagnosis included were oral erythema multiforme, acute herpetic stomatitis, autoimmune vescicullobullous lesions such as pemphigus vulgaris or bullous pemphigoid.

Investigations carried out was complete hemogram, RBS, and serum creatinine levels which were in normal range.

Diagnosis was made based on clinical picture. Acute onset of ulcerations with positive drug history in our case ruled out the possibility of autoimmunevescicullobullous lesions like pemphigus vulgaris or bullous pemphigoid. Absence of gingival ulceration and extensive irregular ulcerations involving the lining nonkeratinized mucosa in our patient were suggestive of erythema multiforme rather than herpetic lesionswhich are more common in the keratinized mucosa. Also ulcers seen in herpetic lesions are smaller with regular borders than ulcers associated with EM.

Based on these findings final diagnosis of erythema multiforme was given. Patient was asked to stop the use of ibuprofen and was given prednisolone 10 mg three times a day for eight days. Patient was followed up. After 2 days of therapy, patient showed reduction in symptoms and lesion (Fig4), while after 8 days complete resolution of lesion with scarring of lower lip and pigmentation of buccal mucosa was seen (Fig 5).

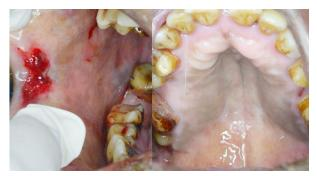

Fig. 5: After 2 days of therapy, reduction in erythema and ulceration over buccal mucosa and soft palate

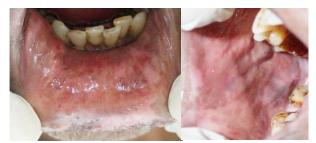

Fig. 6: Complete resolution of lesions

#### Discussion

Erythema multiforme (EM) is an acute inûammatory disease of the skin and mucous membranes. The disease was first recognized in 1817 by Batemanand Bulkley and in 1846, reported the first American cases as "Herpes Iris." Later in 1866, Hebrafully described the morphologic features of the eruption under the term "erythema exsudativum multiforme" and also recognized erythema multiforme to be of internalor systemic origin and not local in causation. Erythema multiforme was supposed to be essentially cutaneous inlocation with oral mucosal involvement present in about 25 per cent of the cases, but the association ofsevere vesiculobullous oral mucosal lesions with a paucity of cutaneous lesions and in some instances occurrence of severe mucous membrane with entire absence of askin eruption, produced a confusing and bizarreclinical pictures. Some investigators described theseunusual mucous membrane manifestations of erythema multiforme as new diseases [5]. In 1916, Rendu, termed a severebullous stomatitis associated with similar lesions on the conjunctival, anal, and penile mucous membranes and acutaneous vesicular eruption, "Ectodermose Erosive Pluriorificielle."

Baader, in 1925, named severe erythema multiforme of the oral cavity associated with cutaneous lesions," Dermatostomatitis." Stevens and Johnson in 1922, reported erythema multiforme with predominant involvementof the oral and conjunctival mucous membranes as "a neweruptive fever associated with stomatitis and ophthalmia." This syndrome has also been referred to in the medicalliterature as "Stevens-Johnson disease." The erythemamultiforme group may also belong the "triple syndromecomplex" of Behcet consisting of ulcerations of the oraland genital mucous membranes associated with retinitis andiridocyclitis. Later in 1968, Kenneth described oral lesions typical of EM as an inflammatory oral disorder but without any skin involvement [6].

#### Etiology and Pathophysiology

EM is a hypersensitivity Reaction, results from Tcell-mediated immune reaction to the precipitating agent, which lead to a cytotoxic immunological attack on keratinocytes that express non-self antigens, with subsequent to subepithelial and intra-epithelial vesiculation; that leads to widespread blistering and erosions.<sup>1</sup>

There are various precipitating factors and Herpes simplex virus (HSV) is the most commonly identified etiology, accounting for more than 50 percent of cases. Fungal infection, Mycoplasma pneumoniae is another commonlyreported etiology, especially in children [7].

The medications most often associated with erythema multiforme are barbiturates, hydantoins, nonsteroidal anti-inflammatory drugs such as diclofenac, ibuprofen, and salicylates, penicillins, phenothiazines, and sulfonamides. In addition, there have been reports of erythema multiforme associated with vaccines (diphtheria-tetanus, hepatitis B, smallpox), other viruses (varicella zoster virus, hepatitis C, cytomagalovirus, and human immunodeficiency virus). Recurrent erythema multiforme often is secondary to HSV-1 and -2 reactivation [8].

The pathogenesis of herpes-associated erythema multiforme has been well studied and is consistent with a delayed-type hypersensitivity reaction. The disease begins with the transport of viral DNA fragments to distant skin sites by peripheral blood mononuclear cells. HSV genes within DNA fragments are expressed on keratinocytes, leading to the recruitment of HSV specific CD4+ T1 cells (helper T cells involved in cell-mediated immunity). The CD4+ cellsrespond to viral antigens with production f interferon- $\gamma$ , initiating an inflammatory cascade. In drug associated erythema multiforme lesions test positive for tumor necrosis factor  $\alpha$  and not interferon- $\gamma$  as in herpes associated erythema multiforme lesions [9].

#### Clinicalmanifestation

Erythema multiforme usually occurs in adults 20 to 40 years of age, although it can occur in patients of all ages. The disease is more common in males than females in a ratio of 3:2. Erythema multiforme has been classified as minor, major, Stevens-Johnson syndrome (SJS) or toxic epidermal necrolysis(TEN), where erythema multiforme minor is the mildest type of lesion and toxic epidermal necrolysis the most severe. In Erythema multiforme minor, major and SJS Body surface area with epidermal detachment is less than 10% while in TEN it is more than 10% [10].

General Features-Erythema multiforme is associated with an acute onset and, usually, mild or no prodromal symptoms. Fever, lymphadenopathy, malaise, headache, cough, sore throat and polyarthralgia may be noticed as much as 1 week before the onset of surface erythema or blisters. Lesions may appear as irregular red macules, papules and vesicles that collapse and gradually enlarge to form plaques on the skin. Moreover, crusting and blistering sometimes occur in the centre of the skin lesions, resulting in concentric rings resembling a "bull's eye" (target lesion) [11].

Oral features - Oral EM is chronically recurrent condition, with frequency of episodes varying from every 3 weeks to once yearly. Episodes may be cyclic with duration varying from 10 days to 6 weeks. The common sites involved are lips, buccal mucosa, and tongue. Oral lesions are usually erythematous macules on the lips and buccal mucosa, followed by epithelial necrosis, bullae and ulcerations with an irregular outline and a strong inflammatory halo. Bloody encrustations can also be seen on the lips [12].

#### Diagnosis

There is no specific diagnostic test for EM. Cytologic smears and virus isolation may be done to eliminate the possibility of primary herpes infection.Biopsies are advisedonly in the early vesicular lesions and not in the ulcerated ones ashistopathologic appearances are nonspecific. The histologic picture shows a perivascular lymphocytic inûltrate, non-specific immune deposits of IgM, fibrin at these sites and epithelial edema and hyperplasia [1,13].

Thus the diagnosis is made on the basis of the total clinical picture and by excluding other oral inflammatory and vescicullobullous lesions. Features more suggestive of EM are the acute onset (or recurrent nature), oral lesions typically located on the lip and anteriorly in the mouth, and pleomorphic skin lesions (typical and atypical target lesions). These findings differentiate EM from other vescicullobullous lesions like pemphigus vulgaris or bullous pemphigoid. Also oral EM lesions are larger, irregular, deeper, and often bleed. Based on these clinical appearance it is differentiated from viral lesions, which are small, round, symmetric, and shallow. In bullous lichen planus, lesions that may have similar ulcerations but presence of Wickham's striae, which is absent in EM is a differentiating feature. Anaphylactic stomatitis often shows urticarial skin reactions with other signs and symptoms of anaphylaxis which will be absent in EM [14,15].

#### Management

Mild cases of oral EM can be treated palliatively with analgesics for oral pain, viscous lidocaine rinses, soothening mouth rinses, bland soft diet, avoidance of acidic and spicy food, systemic and topicalantibiotics to prevent secondary infection. Moderate to severe oral EM may be treated with a short course of systemic corticosteroids in patients without significant contraindications to their use. An initial dose of 30 mg/d to 50 mg/d of prednisone or methylprednisolone for several days, which is then tapered, is helpful in shortening the healing time of EM, particularly when therapy is started early in the course of the disease. Triggering agent should also be identified. If it is found to be HSV infection patients have to be put on antiviral medications while it is an adverse drug reaction, the drug is immediately stopped [16,17].

#### Conclusion

Oral erythema multiforme is a rare vesiculoulcerative disorder which is often triggered by HSV infections and rarely by adversedrug reactions. Diagnosis is based on clinical presentation with no specific diagnostic test. Thus identification of associated triggering agent is important for therecognition and management of erythema multiforme. Management depends on severity of lesions which varies from supportive care to corticosteroid therapy.

#### References

- Lynch MA, editor. Burket's oral medicine: diagnosis and treatment. Lippincott; 1977.
- Aurelian L, Ono F, Burnett J. Herpes simplex virus (HSV)-associated erythema multiforme (HAEM): a viral disease with an autoimmune component. Dermatology online journal. 2003 Jan 1; 9(1).
- Katz J, Liveh A, Shemer J, Danon YL, Peretz B. Herpes simplex-associated erythema multiforme (HAEM): a clinical therapeutic dilemma. Pediatric dentistry. 1999; 21: 359-62.
- Joseph TI, Vargheese G, George D, Sathyan P. Drug induced oral erythema multiforme: A rare and less recognized variant of erythema multiforme. Journal of oral and maxillofacial pathology: JOMFP. 2012 Jan; 16(1): 145.
- Robinson SS, Tasker S. Severe Stomatitis Due To Erythema Multiforme—Its Differentiation from Human Foot And Mouth Disease. California medicine. 1948 Aug; 69(2): 140.
- Shah SN, Chauhan GR, Manjunatha BS, DaGruS K. Drug Induced Erythema Multiforme: Two Case Series with Review of Literature. Journal of clinical and diagnostic research: JCDR. 2014 Sep; 8(9): ZH01.
- Patel TK, Barvaliya MJ, Sharma D, Tripathi C. A systematic review of the drug-induced Stevens-Johnson syndrome and toxic epidermal necrolysis in Indian population. Indian Journal of Dermatology, Venereology, and Leprology. 2013 May 1; 79(3): 389.
- 8. Osterne RL, Matos Brito RG, Pacheco IA, Alves AP, Sousa FB. Management of erythema multiforme associated with recurrent herpes infection: a case

report. J Can Dent Assoc. 2009 Oct 1; 75(8): 597-601.

- Lamoreux MR, Sternbach MR, Hsu WT. Erythema multiforme. Am Fam Physician. 2006 Dec 1; 74(11): 1883-8.
- Patil B, Hegde S, Naik S, Sharma R. Oral blistering-Report of two cases of erythema multiforme& literature review. Journal of clinical and diagnostic research: JCDR. 2013 Sep; 7(9): 2080.
- 11. Sokumbi O, Wetter DA. Clinical features, diagnosis, and treatment of erythema multiforme: a review for the practicing dermatologist. International journal of dermatology. 2012 Aug 1; 51(8): 889-902.
- Kohli PS, Kaur J. Erythema multiforme-Oral variant: case report and review of literature. Indian Journal of Otolaryngology and Head & Neck Surgery. 2011 Jul 1; 63(1): 9-12.
- Schifter M, Yeoh SC, Coleman H, Georgiou A. Oral mucosal diseases: the inflammatory dermatoses. Australian dental journal. 2010 Jun 1; 55(s1): 23-38.
- 14. Talacko AA, Gordon AK, Aldred MJ. The patient with recurrent oral ulceration. Australian dental journal. 2010 Jun 1; 55(s1): 14-22.
- Arisawa EA, Almeida JD, Carvalho YR, Cabral LA. Clinicopathological analysis of oral mucous autoimmune disease: A 27-year study. Medicina oral, patologia oral y cirugiabucal. 2008 Mar 1; 13(2): E94-7.
- Michaels B. The role of systemic corticosteroid therapy in erythema multiforme major and Stevens-Johnson syndrome: a review of past and current opinions. The Journal of clinical and aesthetic dermatology. 2009 Mar; 2(3): 51.
- Williams RM, Cocklin RC. Erythema multiformea. Review and contrast from Stevens-Johnson syndrome/toxicepidermal necrolysis. Dent Clin North AM. 2005; 49: 67–76.

# **Special Note!**

Please note that our all Customers, Advertisers, Authors, Editorial Board Members and Editor-in-chief are advised to pay any type of charges against Article Processing, Editorial Board Membership Fees, Postage & Handling Charges of author copy, Purchase of Subscription, Single issue Purchase and Advertisement in any Journal directly to Red Flower Publication Pvt. Ltd. Nobody is authorized to collect the payment on behalf of Red Flower Publication Pvt. Ltd. and company

Nobody is authorized to collect the payment on behalf of Red Flower Publication Pvt. Ltd. and o is not responsible of respective services ordered for.

## Application of Systemic Coolant in Laser Assisted Plastic Surgery and Dermatosurgery Authors

Pandey S.\*, Chittoria R.K.\*\*, Mohapatra D.P.\*\*\*, Friji M.T.\*\*\*, Dinesh K.S.\*\*\*

Author Affiliation: \*Senior Resident,\*\*Head, \*\*\*Associate Professor, Department of Plastic Surgery, Jawaharlal Institute of Postgraduate Medical Education and Research (JIPMER) Pondicherry India-605006

Reprint Request: Ravi Kumar Chittoria, Head, Department of Plastic Surgery Jawaharlal Institute of Postgraduate Medical Education and Research (JIPMER) Pondicherry India-605006. E-mail: drchittoria@yahoo.com

#### Sir,

Application of lasers in clinical field has gained significant popularity in India. Lasers are one of the most effective modality in practice related to various cosmetic procedures. Laser was introduced by Maiman in 1960. Various types of lasers used in practice are CO2 (Carbon Dioxide) Laser, Neodymium Doped Yttrium Aluminium Garnet (Nd: YAG) lasers, Holmium Yttrium Aluminium Garnet (Ho: YAG) laser, Er,Cr: YSGG (Erbium, Chromium doped Yttrium Scandium Gallium Garnet) Laser, Neodymium doped Yttrium Aluminum Perovskite (Nd: YAP) laser, Gallium arsenide (GaAs) laser, Argoncame and Diode laser [1].

Various effects of laser are warming, welding, coagulation, protein denaturation, drying, vaporization and carbonization of the tissues. Because of production of significant heat and possibility of damage to surrounding tissues cooling is necessary before and after the application of lasers. Various

studies have shown the importance of cooling system in laser assisted surgical procedures [2,3].

Various methods have been used traditionally for skin cooling like spray method, contact methods using chilled gel/ice, freeze method, gas technique etc [4] (Figure 1).

We conduct anti aging and regenerative medicine clinic in our department and we use to apply lasers in management of various procedures. An effective pre operative and post operative cooling is must in laser surgery to enhance patient's co operation and to decrease laser induced side effects like erythema, blisters, burning, itching etc. Initially we used traditional methods of skin cooling like ice packs and frozen gel. We found certain disadvantage of these techniques like-

- Cumbersome for the person to hold and apply
- Being a contact method, carries a risk of making the field unsterile
- Starts melting after some times and hence delivers sub optimal cooling
- Difficult to reapply during surgery if previous effect is gone

We started using a systemic coolant "Cryo 6 Skin Cooling System" to serve this purpose (Figure 2). It

© Red Flower Publication Pvt. Ltd.

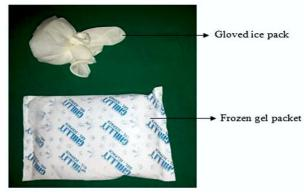

Fig. 1: Maerials used in traditional methods of skin cooling

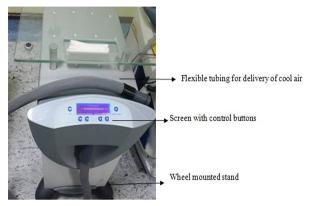

Fig. 2: Systemic skin coolant

works by drawing the room air in to the device, filters and cools the air at around minus 32 degree centigrade. Skin cooling can be controlled by changing the flow rate. The cool air reaches at desired spot by a flexible tubing system with an output nozzle.

We found it as an effective technique for skin cooling in laser surgery with following advantages-

- · Easy to apply
- No contact hence no risk of infection
- Provides effective cooling in relatively shorter duration
- Provides instant anesthesia to local tissue
- More suitable for intra operative cooling as compared to ice packs
- As it uses room air hence no risk of interaction at tissue interface unlike in gas cooling systems.
- Small size equipment, portable.

Through this article we would like to highlight the use of systemic coolant in laser surgeries. this is an easy and effective technique for skin cooling in laser surgeries.

#### References

- 1. Maiman TH. Stimulated optical radiation in ruby. Nature. 1960; 187: 493-4.
- Chan HH, Lam LK, Wong DS, Wei WI. Role of skin cooling in improving patient tolerability of Qswitched Alexandrite (QS Alex) laser in nevus of Ota treatment. Lasers Surg Med. 2003; 32(2): 148-51.
- 3. Nelson JS, Majaron B, Kelly KM. Active skin cooling in conjunction with laser dermatologic surgery: Semin Cutan Med Surg. 2000 Dec; 19(4): 253-66.
- Zenzie H, Altshuler G, Smirnov M, Anderson R. Evaluation of Cooling Methods for Laser Dermatology. Lasers in Surgery and Medicine. 2000; 26: 130–144.

Manuscripts must be prepared in accordance with "Uniform requirements for Manuscripts submitted to Biomedical Journal" developed by international committee of medical Journal Editors.

#### **Types of Manuscripts and Limits**

Original articles: Up to 3000 words excluding references and abstract and up to 10 references.

Review articles: Up to 2500 words excluding references and abstract and up to 10 references.

Case reports: Up to 1000 words excluding references and abstract and up to 10 references.

#### **Online Submission of the Manuscripts**

Articles can also be submitted online from http:// rfppl.co.in/customer\_index.php.

I) First Page File: Prepare the title page, covering letter, acknowledgement, etc. using a word processor program. All information which can reveal your identity should be here. use text/rtf/doc/PDF files. Do not zip the files.

2) Article file: The main text of the article, beginning from Abstract till References (including tables) should be in this file. Do not include any information (such as acknowledgement, your name in page headers, etc.) in this file. Use text/rtf/doc/PDF files. Do not zip the files. Limit the file size to 400 Kb. Do not incorporate images in the file. If file size is large, graphs can be submitted as images separately without incorporating them in the article file to reduce the size of the file.

3) Images: Submit good quality color images. Each image should be less than 100 Kb in size. Size of the image can be reduced by decreasing the actual height and width of the images (keep up to 400 pixels or 3 inches). All image formats (jpeg, tiff, gif, bmp, png, eps etc.) are acceptable; jpeg is most suitable.

Legends: Legends for the figures/images should be included at the end of the article file.

If the manuscript is submitted online, the contributors' form and copyright transfer form has to be submitted in original with the signatures of all the contributors within two weeks from submission. Hard copies of the images (3 sets), for articles submitted online, should be sent to the journal office at the time of submission of a revised manuscript. Editorial office: Red Flower Publication Pvt. Ltd., 48/41-42, DSIDC, Pocket-II, Mayur Vihar Phase-I, Delhi – 110 091, India, Phone: 91-11-45796900, 22754205, 22756995, Fax: 91-11-

22754205, E-mail: author.rfp@gmail.com, customer.rfp@gmail.com,Website: www.rfppl.co.in

#### Preparation of the Manuscript

The text of observational and experimental articles should be divided into sections with the headings: Introduction, Methods, Results, Discussion, References, Tables, Figures, Figure legends, and Acknowledgment. Do not make subheadings in these sections.

#### Title Page

The title page should carry

- 1) Type of manuscript (e.g. Original article, Review article, Case Report)
- The title of the article, should be concise and informative;
- 3) Running title or short title not more than 50 characters;
- The name by which each contributor is known (Last name, First name and initials of middle name), with his or her highest academic degree(s) and institutional affiliation;
- The name of the department(s) and institution(s) to which the work should be attributed;
- 6) The name, address, phone numbers, facsimile numbers and e-mail address of the contributor responsible for correspondence about the manuscript; should be mentoined.
- The total number of pages, total number of photographs and word counts separately for abstract and for the text (excluding the references and abstract);
- 8) Source(s) of support in the form of grants, equipment, drugs, or all of these;
- 9) Acknowledgement, if any; and
- If the manuscript was presented as part at a meeting, the organization, place, and exact date on which it was read.

#### Abstract Page

The second page should carry the full title of the manuscript and an abstract (of no more than 150 words for case reports, brief reports and 250 words for original articles). The abstract should be structured and state the Context (Background), Aims, Settings and Design, Methods and Materials, Statistical analysis used, Results and Conclusions. Below the abstract should provide 3 to 10 keywords.

#### Introduction

State the background of the study and purpose of the study and summarize the rationale for the study or observation.

#### Methods

The methods section should include only information that was available at the time the plan or protocol for the study was written such as study approach, design, type of sample, sample size, sampling technique, setting of the study, description of data collection tools and methods; all information obtained during the conduct of the study belongs in the Results section.

Reports of randomized clinical trials should be based on the CONSORT Statement (http://www. consort-statement.org). When reporting experiments on human subjects, indicate whether the procedures followed were in accordance with the ethical standards of the responsible committee on human experimentation (institutional or regional) and with the Helsinki Declaration of 1975, as revised in 2000 (available at http://www.wma.net/e/policy/l 7c\_e.html).

#### Results

Present your results in logical sequence in the text, tables, and illustrations, giving the main or most important findings first. Do not repeat in the text all the data in the tables or illustrations; emphasize or summarize only important observations. Extra or supplementary materials and technical details can be placed in an appendix where it will be accessible but will not interrupt the flow of the text; alternatively, it can be published only in the electronic version of the journal.

#### Discussion

Include summary of key findings (primary outcome measures, secondary outcome measures, results as they relate to a prior hypothesis); Strengths and limitations of the study (study question, study design, data collection, analysis and interpretation); Interpretation and implications in the context of the totality of evidence (is there a systematic review to refer to, if not, could one be reasonably done here and now?, What this study adds to the available evidence, effects on patient care and health policy, possible mechanisms)? Controversies raised by this study; and Future research directions (for this particular research collaboration, underlying mechanisms, clinical research). Do not repeat in detail data or other material given in the Introduction or the Results section.

#### References

List references in alphabetical order. Each listed reference should be cited in text (not in alphabetic order), and each text citation should be listed in the References section. Identify references in text, tables, and legends by Arabic numerals in square bracket (e.g. [10]). Please refer to ICMJE Guidelines (http://www.nlm.nih.gov/bsd/uniform\_ requirements.html) for more examples.

#### Standard journal article

[1] Flink H, Tegelberg Å, Thörn M, Lagerlöf F. Effect of oral iron supplementation on unstimulated salivary flow rate: A randomized, double-blind, placebo-controlled trial. J Oral Pathol Med 2006; 35: 540-7.

[2] Twetman S, Axelsson S, Dahlgren H, Holm AK, Källestål C, Lagerlöf F, et al. Caries-preventive effect of fluoride toothpaste: A systematic review. Acta Odontol Scand 2003; 61: 347-55.

#### Article in supplement or special issue

[3] Fleischer W, Reimer K. Povidone iodine antisepsis. State of the art. Dermatology 1997; 195 Suppl 2: 3-9.

#### Corporate (collective) author

[4] American Academy of Periodontology. Sonic and ultrasonic scalers in periodontics. J Periodontol 2000; 71: 1792-801.

#### Unpublished article

[5] Garoushi S, Lassila LV, Tezvergil A, Vallittu PK. Static and fatigue compression test for particulate filler composite resin with fiber-reinforced composite substructure. Dent Mater 2006.

#### Personal author(s)

[6] Hosmer D, Lemeshow S. Applied logistic regression, 2<sup>nd</sup> edn. New York: Wiley-Interscience; 2000.

#### Chapter in book

[7] Nauntofte B, Tenovuo J, Lagerlöf F. Secretion and composition of saliva. In: Fejerskov O, Kidd EAM,

editors. Dental caries: The disease and its clinical management. Oxford: Blackwell Munksgaard; 2003. p. 7-27.

#### No author given

[8] World Health Organization. Oral health surveys - basic methods, 4<sup>th</sup> edn. Geneva: World Health Organization; 1997.

#### Reference from electronic media

[9] National Statistics Online—Trends in suicide by method in England and Wales, 1979-2001. www.statistics.gov.uk/downloads/theme\_health/ HSQ 20.pdf (accessed Jan 24, 2005): 7-18. Only verified references against the original documents should be cited. Authors are responsible for the accuracy and completeness of their references and for correct text citation. The number of reference should be kept limited to 20 in case of major communications and 10 for short communications.

More information about other reference types is available at www.nlm.nih.gov/bsd/uniform\_ requirements.html, but observes some minor deviations (no full stop after journal title, no issue or date after volume, etc).

#### Tables

Tables should be self-explanatory and should not duplicate textual material.

Tables with more than 10 columns and 25 rows are not acceptable.

Table numbers should be in Arabic numerals, consecutively in the order of their first citation in the text and supply a brief title for each.

Explain in footnotes all non-standard abbreviations that are used in each table.

For footnotes use the following symbols, in this sequence: \*,  $\P$ , †, ‡‡,

#### Illustrations (Figures)

Graphics files are welcome if supplied as Tiff, EPS, or PowerPoint files of minimum 1200x1600 pixel size. The minimum line weight for line art is 0.5 point for optimal printing.

When possible, please place symbol legends below the figure instead of to the side.

Original color figures can be printed in color at the editor's and publisher's discretion provided the author agrees to pay. Type or print out legends (maximum 40 words, excluding the credit line) for illustrations using double spacing, with Arabic numerals corresponding to the illustrations.

#### Sending a revised manuscript

While submitting a revised manuscript, contributors are requested to include, along with single copy of the final revised manuscript, a photocopy of the revised manuscript with the changes underlined in red and copy of the comments with the point to point clarification to each comment. The manuscript number should be written on each of these documents. If the manuscript is submitted online, the contributors' form and copyright transfer form has to be submitted in original with the signatures of all the contributors within two weeks of submission. Hard copies of images should be sent to the office of the journal. There is no need to send printed manuscript for articles submitted online.

#### Reprints

Journal provides no free printed reprints, however a author copy is sent to the main author and additional copies are available on payment (ask to the journal office).

#### Copyrights

The whole of the literary matter in the journal is copyright and cannot be reproduced without the written permission.

#### Declaration

A declaration should be submitted stating that the manuscript represents valid work and that neither this manuscript nor one with substantially similar content under the present authorship has been published or is being considered for publication elsewhere and the authorship of this article will not be contested by any one whose name (s) is/are not listed here, and that the order of authorship as placed in the manuscript is final and accepted by the coauthors. Declarations should be signed by all the authors in the order in which they are mentioned in the original manuscript. Matters appearing in the Journal are covered by copyright but no objection will be made to their reproduction provided permission is obtained from the Editor prior to publication and due acknowledgment of the source is made.

#### Abbreviations

Standard abbreviations should be used and be spelt out when first used in the text. Abbreviations should not be used in the title or abstract.

#### Checklist

- Manuscript Title
- Covering letter: Signed by all contributors
- Previous publication/ presentations mentioned, Source of funding mentioned
- Conflicts of interest disclosed

#### Authors

- Middle name initials provided.
- Author for correspondence, with e-mail address provided.
- Number of contributors restricted as per the instructions.
- Identity not revealed in paper except title page (e.g. name of the institute in Methods, citing previous study as 'our study')

#### **Presentation and Format**

- Double spacing
- Margins 2.5 cm from all four sides
- Title page contains all the desired information. Running title provided (not more than 50 characters)
- Abstract page contains the full title of the manuscript
- Abstract provided: Structured abstract provided for an original article.
- Key words provided (three or more)
- Introduction of 75-100 words
- Headings in title case (not ALL CAPITALS). References cited in square brackets
- References according to the journal's instructions

#### Language and grammar

Uniformly American English

- Abbreviations spelt out in full for the first time. Numerals from 1 to 10 spelt out
- Numerals at the beginning of the sentence spelt out

#### **Tables and figures**

- No repetition of data in tables and graphs and in text.
- Actual numbers from which graphs drawn, provided.
- Figures necessary and of good quality (color)
- Table and figure numbers in Arabic letters (not Roman).
- Labels pasted on back of the photographs (no names written)
- Figure legends provided (not more than 40 words)
- Patients' privacy maintained, (if not permission taken)
- Credit note for borrowed figures/tables provided
- Manuscript provided on a CDROM (with double spacing)

#### Submitting the Manuscript

- Is the journal editor's contact information current?
- Is the cover letter included with the manuscript? Does the letter:
- 1. Include the author's postal address, e-mail address, telephone number, and fax number for future correspondence?
- 2. State that the manuscript is original, not previously published, and not under concurrent consideration elsewhere?
- 3. Inform the journal editor of the existence of any similar published manuscripts written by the author?
- Mention any supplemental material you are submitting for the online version of your article. Contributors' Form (to be modified as applicable and one signed copy attached with the manuscript)

Revis	ed Rates for 2017 (Institutional)					
Title		Frequency	Rate	(Rs): India	Rate	(\$):ROW
1	Dermatology International	2	5000	4500	500	450
2	Gastroenterology International	2	5500	5000	550	500
3	Indian Journal of Agriculture Business	2	5000	4500	500	450
4	Indian Journal of Anatomy	3	8000	7500	800	750
5	Indian Journal of Ancient Medicine and Yoga	4	7500	7000	750	700
6	Indian Journal of Anesthesia and Analgesia	3	7000	6500	700	650
7	Indian Journal of Biology	2	5000	3500	400	350
8	Indian Journal of Cancer Education and Research	2	8500	8000	850	800
9	Indian Journal of Communicable Diseases	2	8000	7500	800	750
10	Indian Journal of Dental Education	4	5000	4000	450	400
11	Indian Journal of Forensic Medicine and Pathology	4	15500	15000	1550	1500
12	Indian Journal of Forensic Odontology	2	5000	4000	450	400
13	Indian Journal of Genetics and Molecular Research	2	6500	6000	650	600
14	Indian Journal of Law and Human Behavior	2	5500	5000	550	500
15	Indian Journal of Library and Information Science	3	9000	8500	900	850
16	Indian Journal of Maternal-Fetal & Neonatal Medici		9000	8500	900	850
17	Indian Journal of Medical & Health Sciences	2	6500	6000	650	600
18	Indian Journal of Obstetrics and Gynecology	3	9000	6500	700	650
19	Indian Journal of Pathology: Research and Practice	3	11500	11000	1150	1100
20	Indian Journal of Plant and Soil	2	5500	5000	550	500
21	Indian Journal of Preventive Medicine	2	6500	6000	650	600
22	Indian Journal of Research in Anthropology	2	12000	11500	1200	1150
23	International Journal of Food, Nutrition & Dietetics	3	5000	4500	500	450
24	International Journal of History	2	6500	6000	650	600
25	International Journal of Neurology and Neurosurge	ry 2	10000	9500	1000	950
26	International Journal of Political Science	2	5500	5000	550	500
27	International Journal of Practical Nursing	3	5000	4500	500	450
28	International Physiology	2	7000	6500	700	650
29	Journal of Animal Feed Science and Technology	2	4100	3600	410	360
30	Journal of Cardiovascular Medicine and Surgery	2	10000	8600	910	860
31	Journal of Forensic Chemistry and Toxicology	2	9000	8500	900	850
32	Journal of Microbiology and Related Research	2	8000	7500	800	750
33	Journal of Orthopaedic Education	2	5000	4500	500	450
34	Journal of Pharmaceutical and Medicinal Chemistry	/ 2	16000	15500	1600	1550
36	Journal of Social Welfare and Management	3	7500	7000	750	700
37	Meat Science International	2	5000	4500	500	450
38	New Indian Journal of Surgery	3	7500	6600	710	660
39	Ophthalmology and Allied Sciences	2	5500	5000	550	500
40	Otolaryngology International	2	5000	4500	500	450
41	Pediatric Education and Research	3	7000	6500	700	650
42	Physiotherapy and Occupational Therapy Journal	4	8500	8000	850	800
43	Urology, Nephrology and Andrology International	2	7000	6500	700	650
44	Indian Journal of Emergency Medicine	2	12000	11500	1200	1150
45	Indian Journal of Surgical Nursing	3	5000	4500	500	450
46	Indian Journal of Trauma & Emergency Pediatrics	3	9000	8500	900	850
47	International Journal of Pediatric Nursing	3	5000	4500	500	450
48	Journal of Community and Public Health Nurisng	2	5000	4500	500	450
49	Journal of Geriatric Nursing	2	5000	4500	500	450
50	Journal of Medical Images and Case Reports	2	5000	4500	500	450
51	Journal of Nurse Midwifery and Maternal Health	3	5000	4500	500	450
52	Journal of Organ Transplantation	2	25900	25000	2590	2500
53	Journal of Psychiatric Nursing	3	5000	4500	500	450
54	Psychiatry and Mental Health	2	7500	7000	750	700
L	J . J	_				

Terms of Supply: 1. Agency discount 10%. Issues will be sent directly to the end user, otherwise foreign rates will be charged.

2. All back volumes of all journals are available at current rates.

3. All Journals are available free online with print order within the subscription period.

4. All legal disputes subject to Delhi jurisdiction.

5. Cancellations are not accepted orders once processed.

6. Demand draft / cheque should be issued in favour of "Red Flower Publication Pvt. Ltd." payable at Delhi 7. Full pre-payment is required. It can be done through online (http://rfppl.co.in/subscribe.php?mid=7).

- 8. No claims will be entertained if not reported within 6 months of the publishing date.
- 9. Orders and payments are to be sent to our office address as given above.

10. Postage & Handling is included in the subscription rates.

11. Subscription period is accepted on calendar year basis (i.e. Jan to Dec). However orders may be placed any time throughout the year.

#### Order from

Red Flower Publication Pvt. Ltd., 48/41-42, DSIDC, Pocket-II, Mayur Vihar Phase-I, Delhi - 110 091 (India), Tel: 91-11-22754205, 45796900, Fax: 91-11-22754205. E-mail: customer.rfp@gmail.com, redflowerppl@gmail.com, Website: www.rfppl.co.in

Title	Frequency	Rate (Rs): India	Rate (\$):ROW
Dermatology International	2	5000	500
Gastroenterology International	2	5500	550
Indian Journal of Agriculture Business	2	5000	500
Indian Journal of Anatomy	3	8000	800
Indian Journal of Ancient Medicine and Yoga	4	7500	750
Indian Journal of Anesthesia and Analgesia	3	7000	700
Indian Journal of Anthropology	2	12000	1200
Indian Journal of Biology	2	4000	400
Indian Journal of Cancer Education and Research	2	8500	850
Indian Journal of Communicable Diseases	2	8000	800
Indian Journal of Dental Education	4	4500	450
Indian Journal of Forensic Medicine and Pathology	4	15500	1550
Indian Journal of Forensic Odontology	2	4500	450
Indian Journal of Genetics and Molecular Research	2	6500	650
Indian Journal of Law and Human Behavior	2	5500	550
Indian Journal of Library and Information Science	3	9000	900
Indian Journal of Maternal-Fetal & Neonatal Medicine	2	9000	900
Indian Journal of Medical & Health Sciences	2	6500	650
Indian Journal of Obstetrics and Gynecology	3	9000	900
Indian Journal of Pathology: Research and Practice	3	11500	1150
Indian Journal of Plant and Soil	2	5500	550
Indian Journal of Preventive Medicine	2	6500	650
International Journal of Food, Nutrition & Dietetics	3	5000	500
International Journal of History	2	6500	650
International Journal of Neurology and Neurosurgery	2	10000	1000
International Journal of Political Science	2	5500	550
International Journal of Practical Nursing	3	5000	500
International Physiology	2	7000	700
Journal of Animal Feed Science and Technology	2 2	4100 9100	410 910
Journal of Cardiovascular Medicine and Surgery	2		910
Journal of Forensic Chemistry and Toxicology Journal of Microbiology and Related Research	2	9000 8000	800
Journal of Orthopaedic Education	2	5000	500
Journal of Pharmaceutical and Medicinal Chemistry	2	16000	1600
Journal of Practical Biochemistry and Biophysics	2	5500	550
Journal of Social Welfare and Management	3	7500	750
New Indian Journal of Surgery	3	7100	710
Ophthalmology and Allied Sciences	2	5500	550
Opinianiology and Anied Sciences Otolaryngology International	2	5000	500
Pediatric Education and Research	3	7000	700
Physiotherapy and Occupational Therapy Journal	3 4	8500	850
Urology, Nephrology and Andrology International	2	7000	700
SUPER SPECIALITY JOURNALS	-	,000	,
	2	10000	4000
Indian Journal of Emergency Medicine	2	12000	1200
Indian Journal of Surgical Nursing	3	5000	500
Indian Journal of Trauma & Emergency Pediatrics	3	9000	900
International Journal of Pediatric Nursing	3	5000	500
Journal of Community and Public Health Nurisng	2	5000	500
Journal of Geriatric Nursing	2	5000	500
Journal of Medical Images and Case Reports	2	5000	500
lournal of Nurse Midwifery and Maternal Health	3	5000	500
Journal of Organ Transplantation	2	25900	2590
Journal of Psychiatric Nursing	3 2	5000	500
Psychiatry and Mental Health		7500	750

Advance payment required by Demand Draft payable to
 Cancellation not allowed except for duplicate payment.
 Agents allowed 10% discount.
 Claim must be made within six months from issue date.

#### Order from

Red Flower Publication Pvt. Ltd., 48/41-42, DSIDC, Pocket-II, Mayur Vihar Phase-I, Delhi - 110 091 (India), Tel: 91-11-22754205, 45796900, Fax: 91-11-22754205. E-mail: customer.rfp@gmail.com, redflowerppl@gmail.com, Website: www.rfppl.co.in

## STATEMENT ABOUT OWNERSHIP AND OTHER PARTICULARS "Dermatology International" (See Rule 8)

1. Place of Publication	:	Delhi
2. Periodicity of Publication	:	Quarterly
<ol> <li>Printer's Name</li> <li>Nationality</li> <li>Address</li> </ol>	: : :	<b>Asharfi Lal</b> Indian 3/258-259, Trilok Puri, Delhi-91
<ul><li>4. Publisher's Name</li><li>Nationality</li><li>Address</li></ul>	: : :	<b>Asharfi Lal</b> Indian 3/258-259, Trilok Puri, Delhi-91
5. Editor's Name Nationality Address	: : :	<b>Asharfi Lal</b> (Editor-in-Chief) Indian 3/258-259, Trilok Puri, Delhi-91
6. Name & Address of Individuals who own the newspaper and particulars of shareholders holding more than one per cer of the total capital		<b>Asharfi Lal</b> 3/258-259, Trilok Puri, Delhi-91

I Asharfi Lal, hereby declare that the particulars given above are true to the best of my knowledge and belief.

Sd/-

(Asharfi Lal)

# Indian Journal of Trauma and Emergency Pediatrics

Handsome offer for subscribers!!

Subscribe Indian Journal of Trauma and Emergency Pediatrics and get any one book or both books absolutely free worth Rs.400/-.

## Offer and Subsctription detail

Individual Subscriber One year: Rs.7650/- (select any one book to receive absolutely free) Life membership (valid for 10 years): Rs.76500/- (get both books absolutely free)

Books free for Subscribers of **Indian Journal of Trauma and Emergency Pediatrics.** Please select as per your interest. So, dont' wait and order it now.

Please note the offer is valid till stock last.

## CHILD INTELLIGENCE

**By Dr. Rajesh Shukla** ISBN: 81-901846-1-X, Pb, vi+141 Pages Rs.150/-, US\$50/-Published by **World Information Syndicate** 

## PEDIATRICS COMPANION

By **Dr. Rajesh Shukla** ISBN: 81-901846-0-1, Hb, VIII+392 Pages Rs.250/-, US\$50 Published by **World Information Syndicate** 

Order from **Red Flower Publication Pvt. Ltd.** 48/41-42, DSIDC, Pocket-II Mayur Vihar Phase-I Delhi - 110 091(India) Phone: 91-11-45796900, 22754205, 22756995, Fax: 91-11-22754205 E-mail: customer.rfp@rfppl.co.in, customer.rfp@gmail.com Website: www.rfppl.co.in